GROUP 24

52

Impact of Abnormal Coagulation Criteria on Complications Following Total Knee Arthroplasty



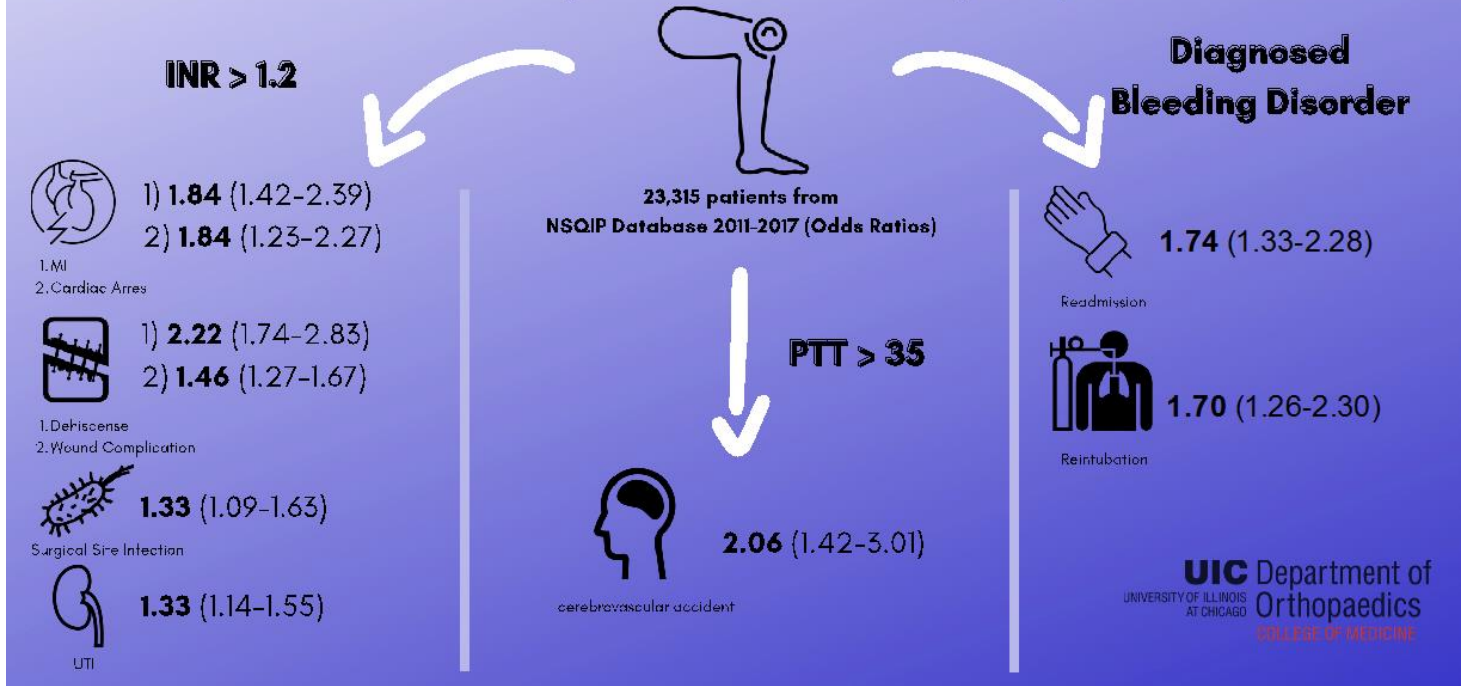

53

Improving Sensitivity of Biopsy During Fixation of Pathologic Fractures

@ucheMD



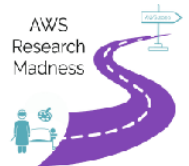

No standardized method of obtaining tissue biopsy in pathologic fractures



Analyzed accuracy of pituitary rongeur as biopsy tool



95.92% of cases had primary malignancy match results of pathology report



References:

1. Hassan K, Kalra S, Moran C. Intraosseous reamings for the histological diagnosis of suspected pathological fractures. *Surgeon*. 2007;5:202-204.
2. Heaver C, Marsh A. Femoral intramedullary biopsy: improving tissue sampling. *Ann R Coll Surg Engl*. 2011;93(5):419-420. doi:10.1308/003588411X582717
3. Afonwi RA, Chaturvedi A, Cattermole HR. Diagnostic use of intraosseous reaming biopsy in metastatic long bone disease. *Ann R Coll Surg Engl*. 2017;99(6):452-455. doi:10.1308/rcsann.2017.0049

Acknowledgements: Dr. Rahul Vaidya, Dr. D. Alexander Hamilton, and the rest of the Department of Orthopaedic Surgery at Detroit Medical Center